



Fig. 1

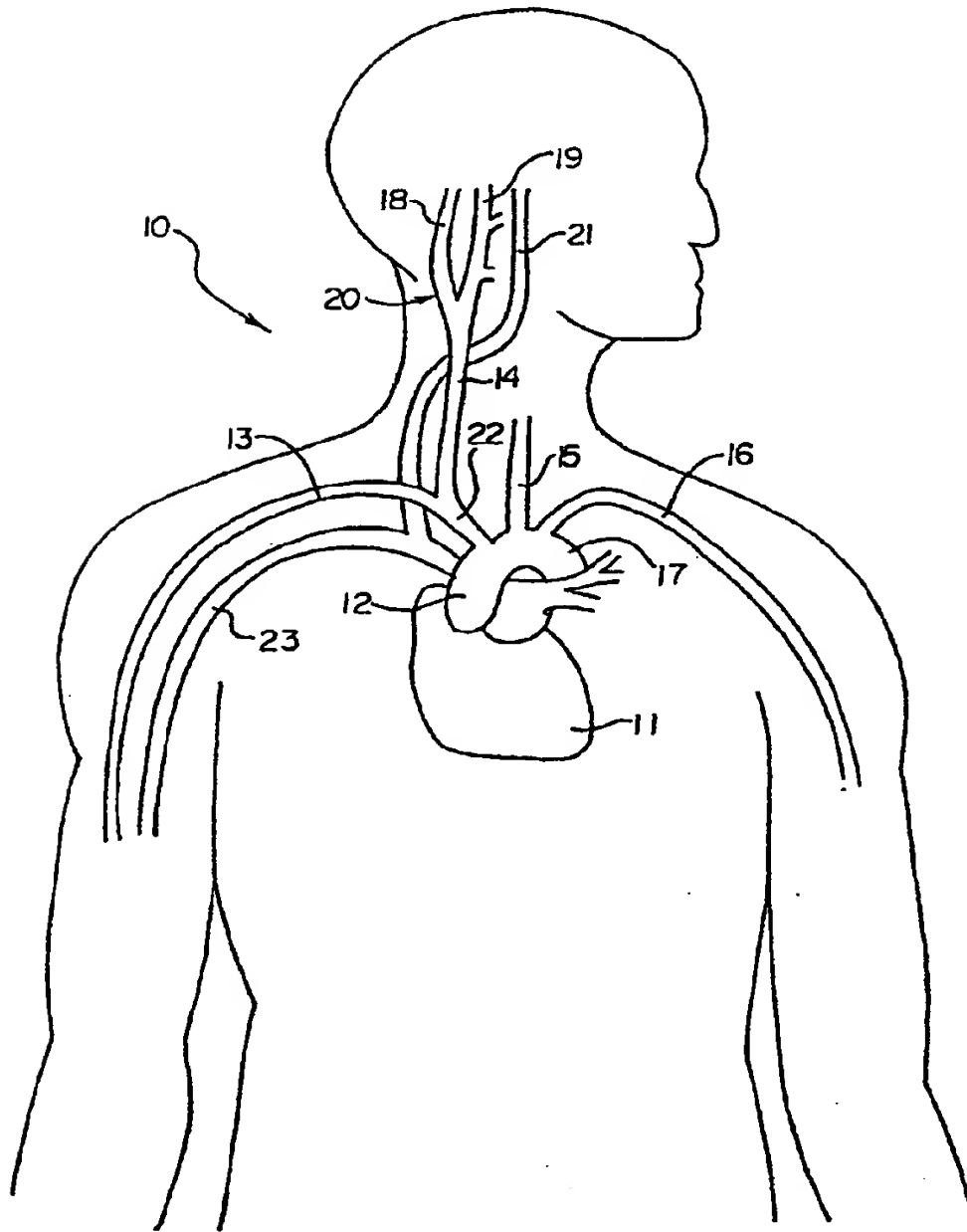

Fig. 2A

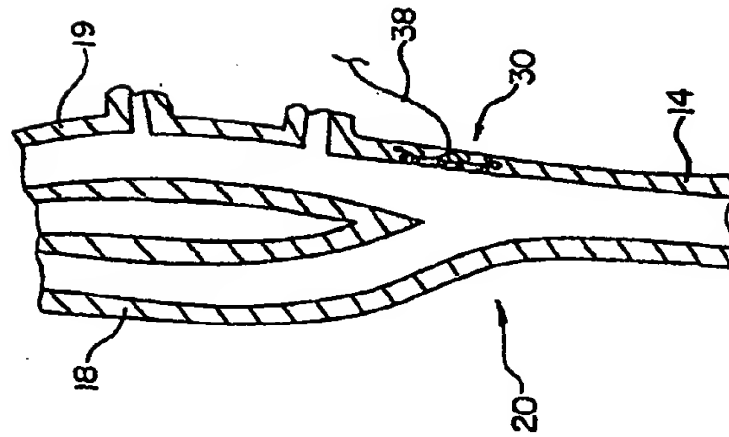

Fig. 2B

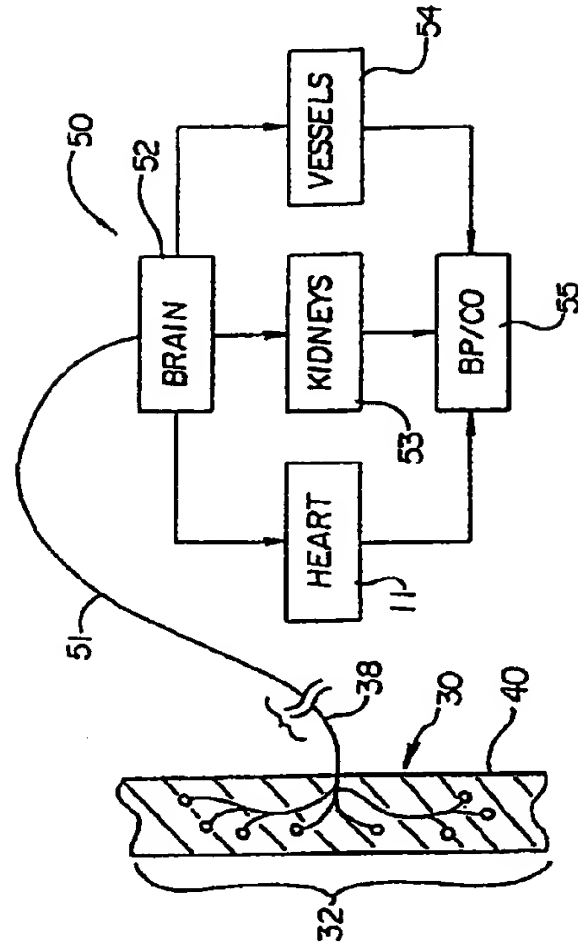

Fig. 3

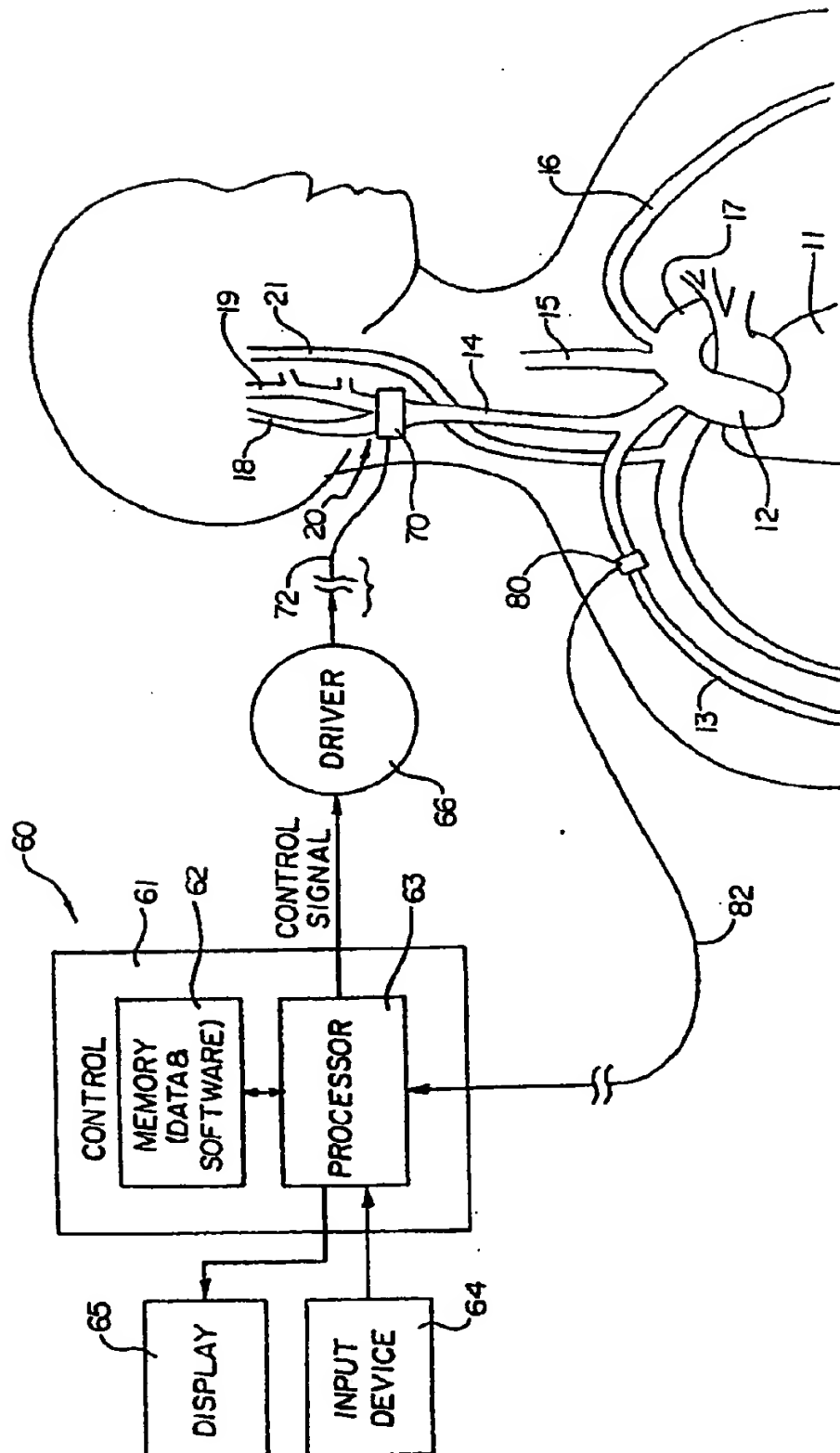

Fig. 4A

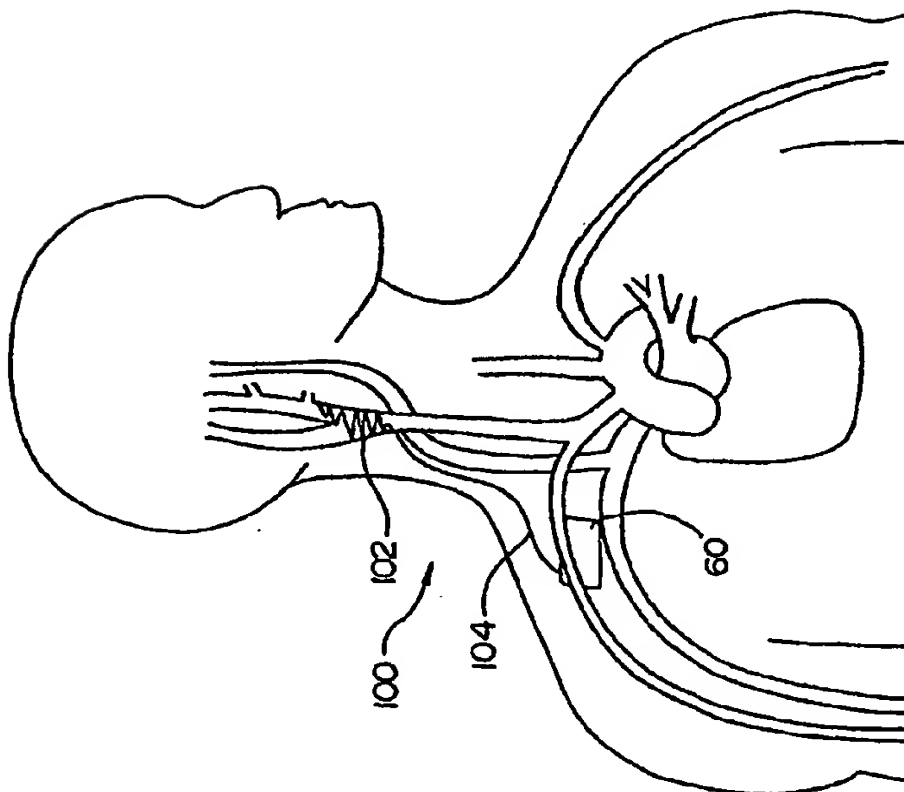

Fig. 4B

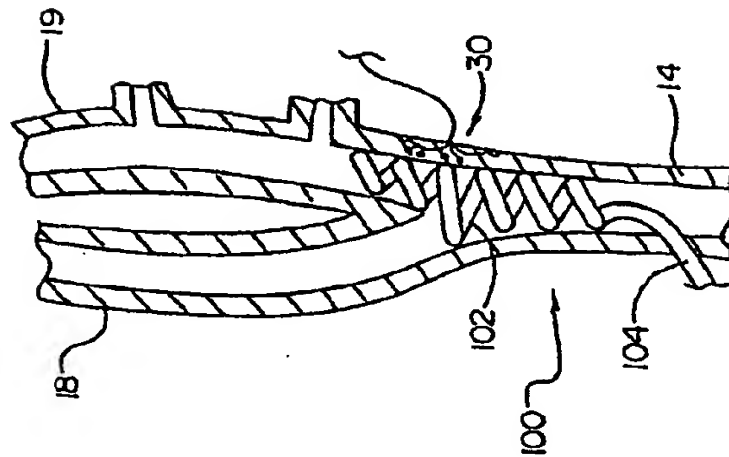

FIG. 1 is a schematic diagram of a human head and neck in profile, showing a surgical approach. A vertical incision line is labeled 120. A horizontal incision line is labeled 122. A curved incision line is labeled 124. A structure labeled 60 is shown within the neck area.



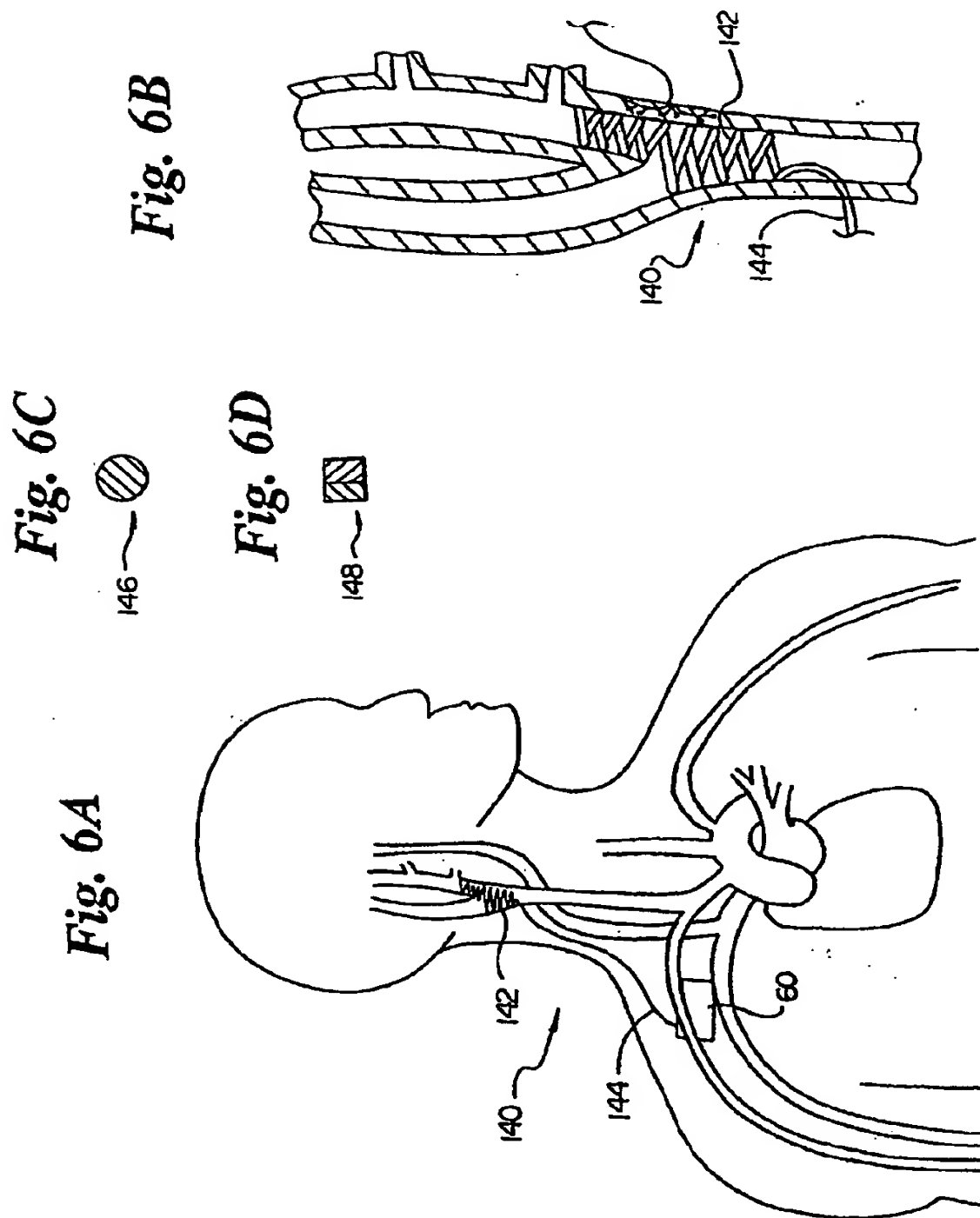

7/32

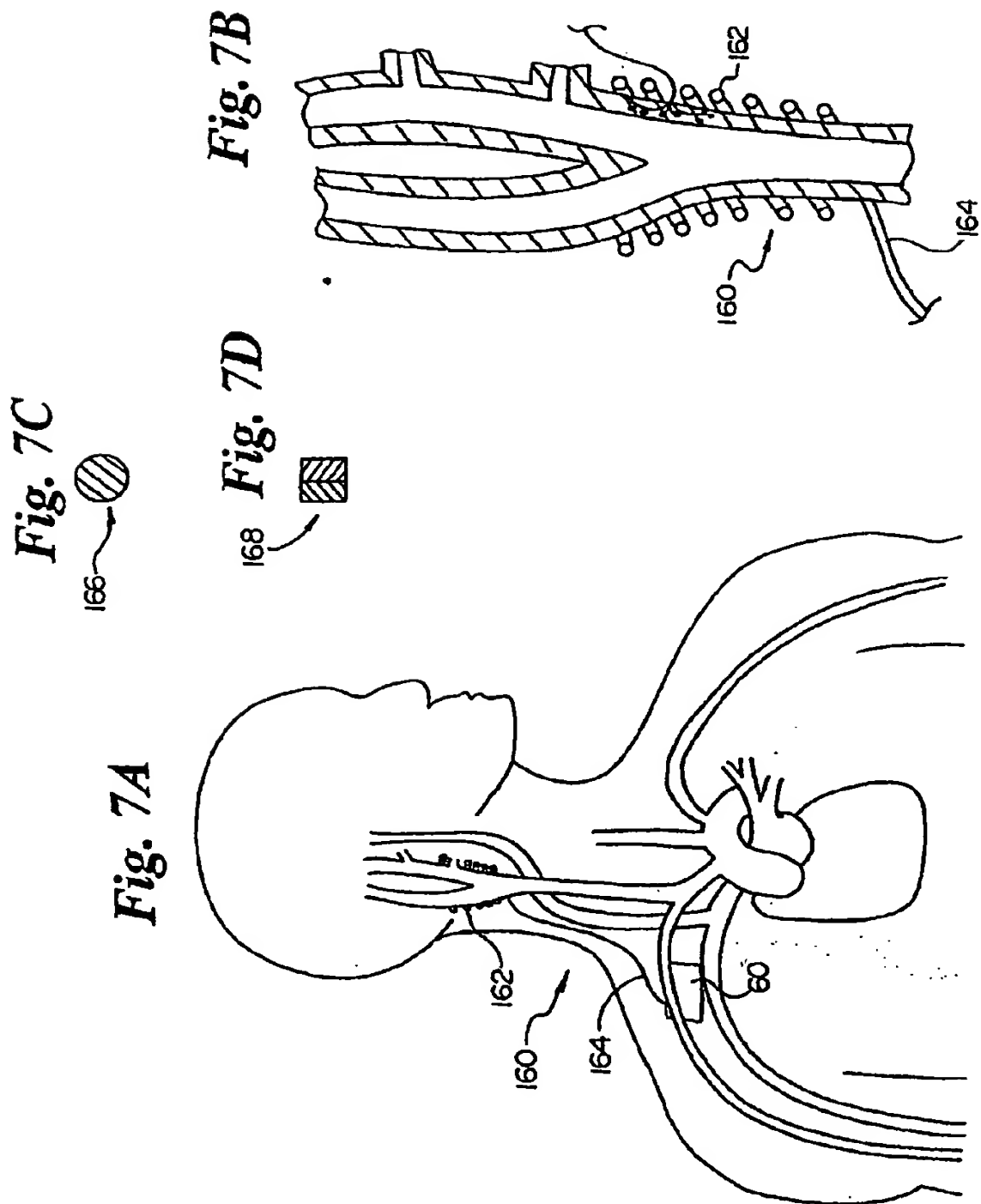

Fig. 8A

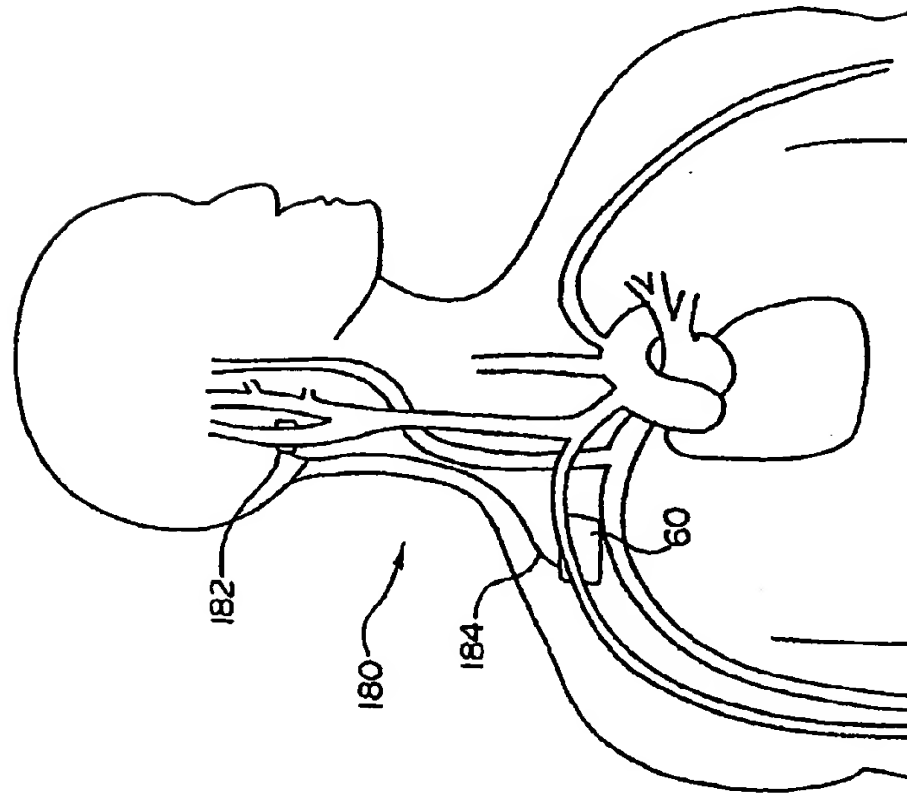

Fig. 8B

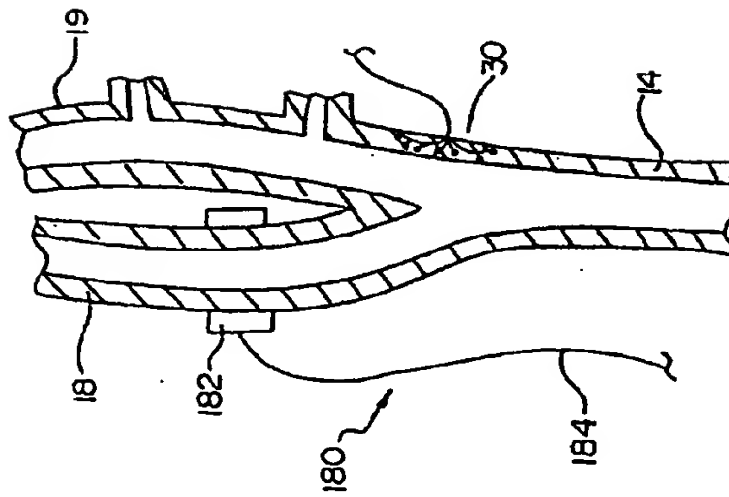

Fig. 9A

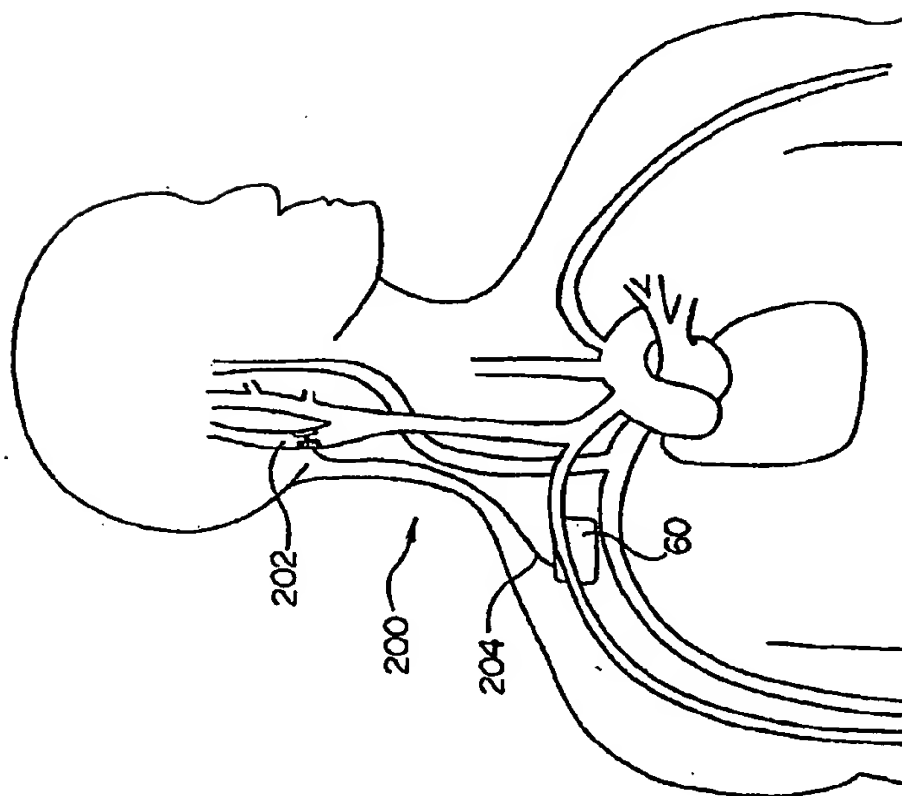

Fig. 9B



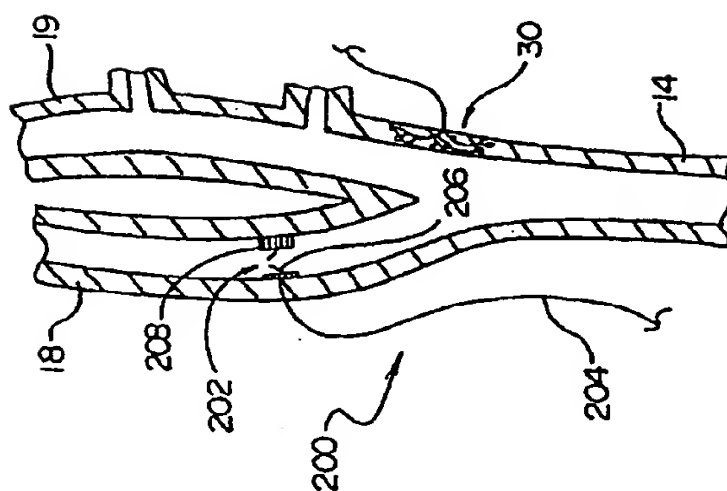

10/32

Fig. 10A

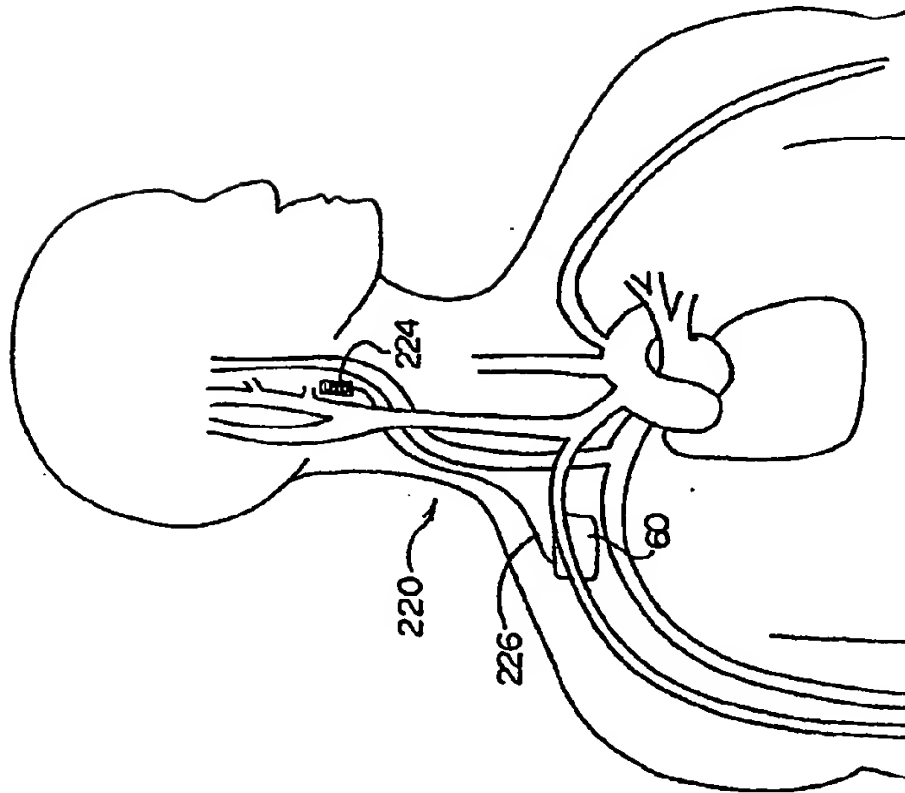

Fig. 10B

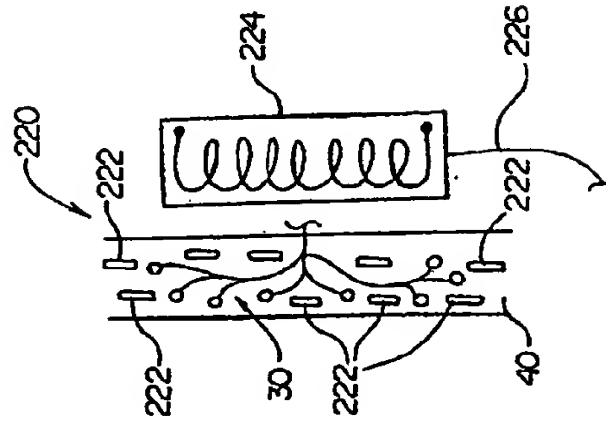

Fig. 11A

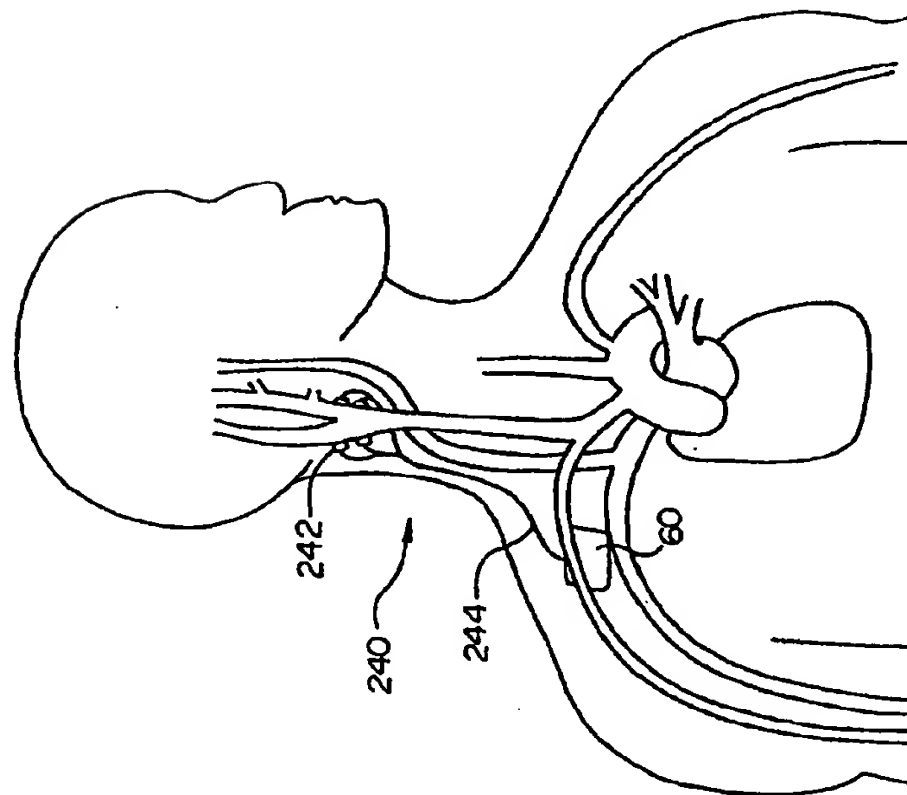

Fig. 11B

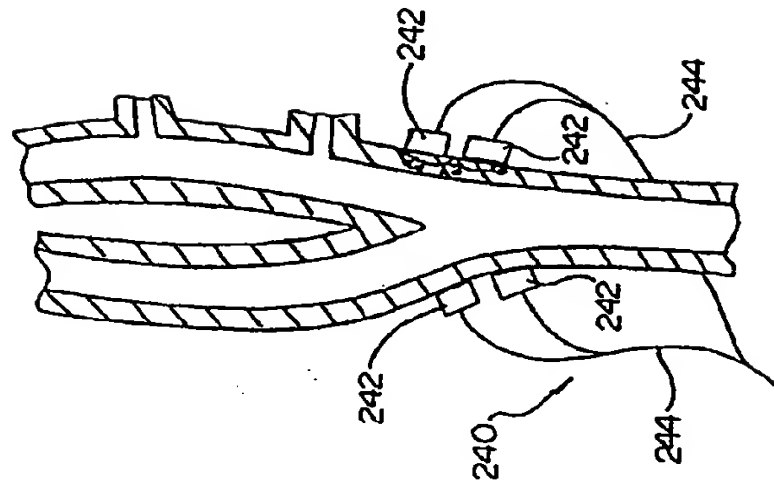

Fig. 12A

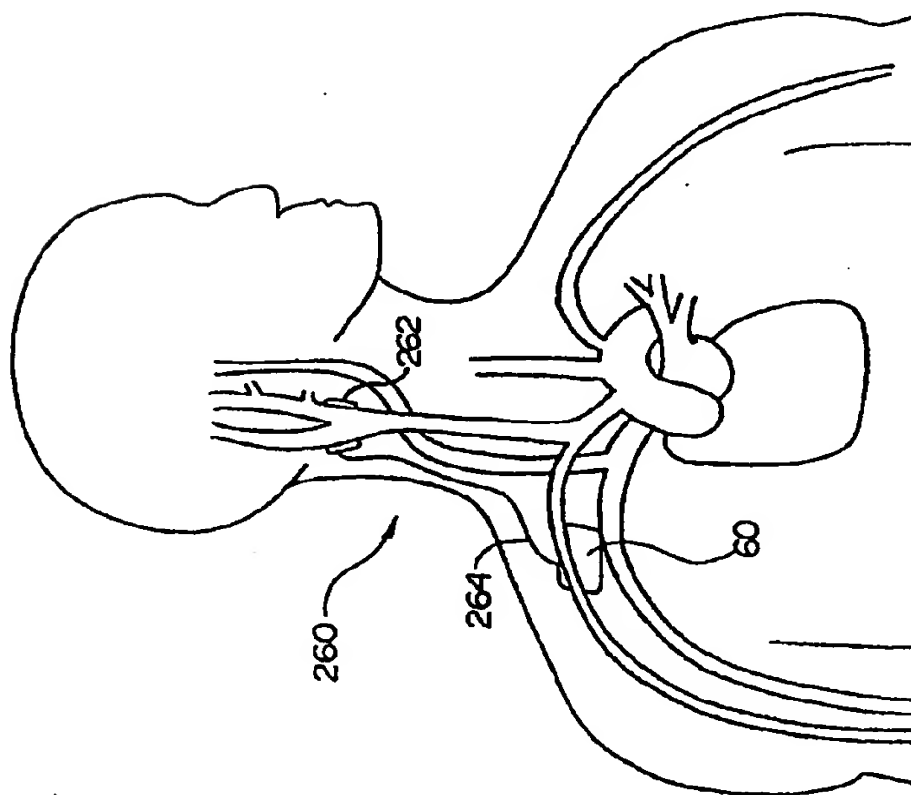

Fig. 12B

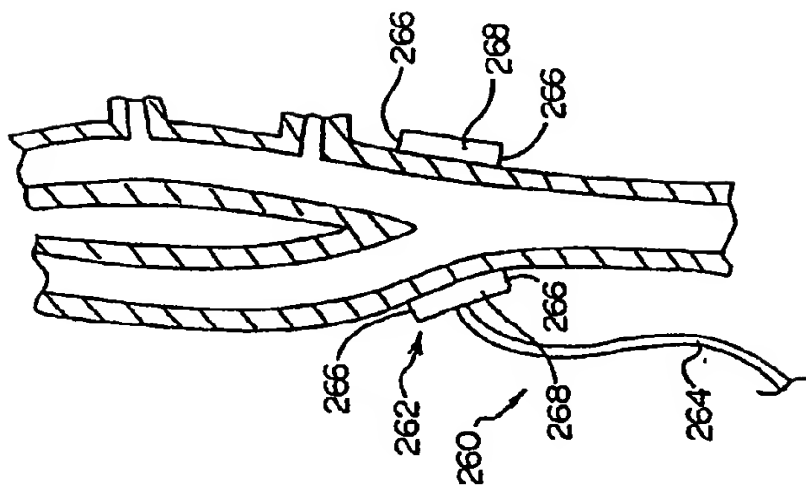

Fig. 13A

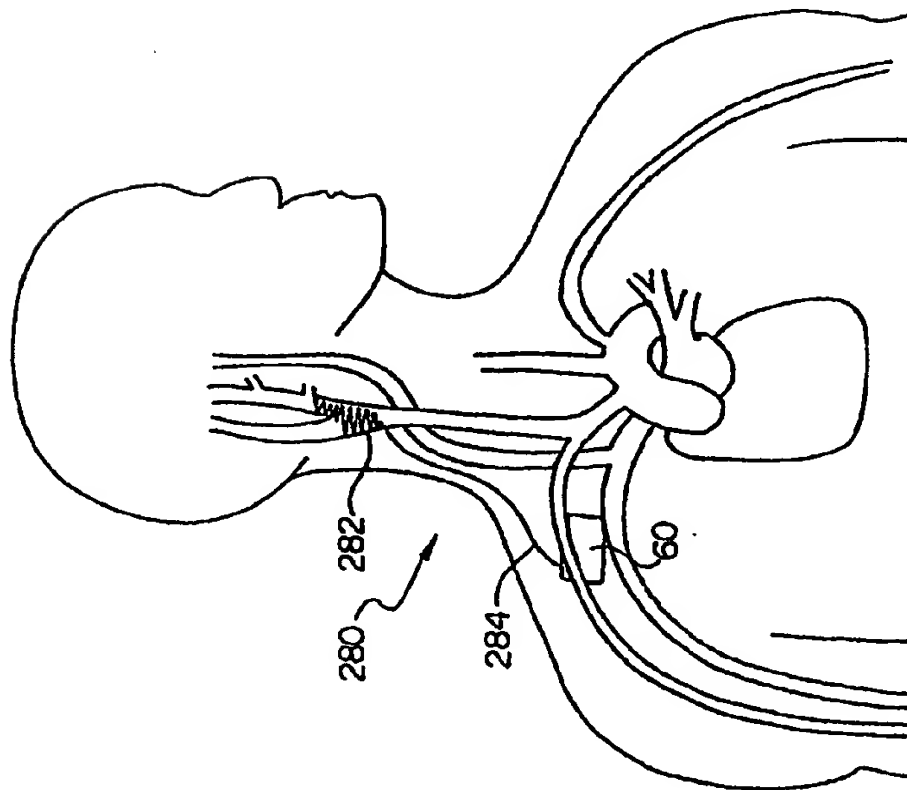

Fig. 13B



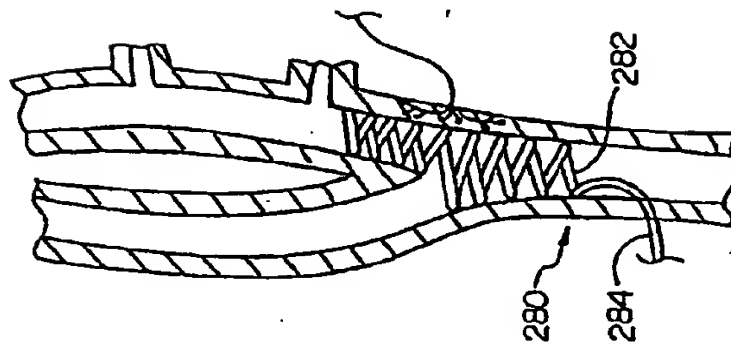

14/32

Fig. 14A

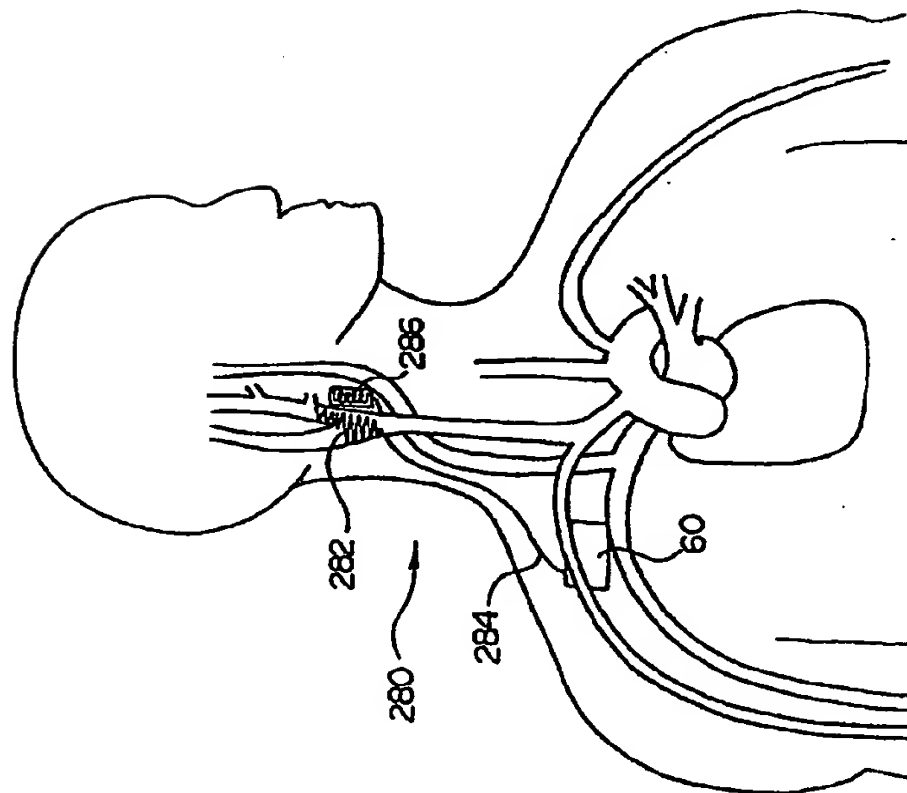

Fig. 14B

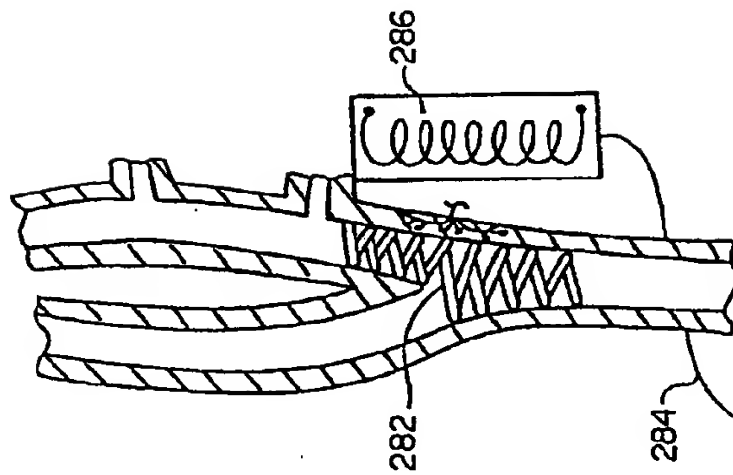

Fig. 15A

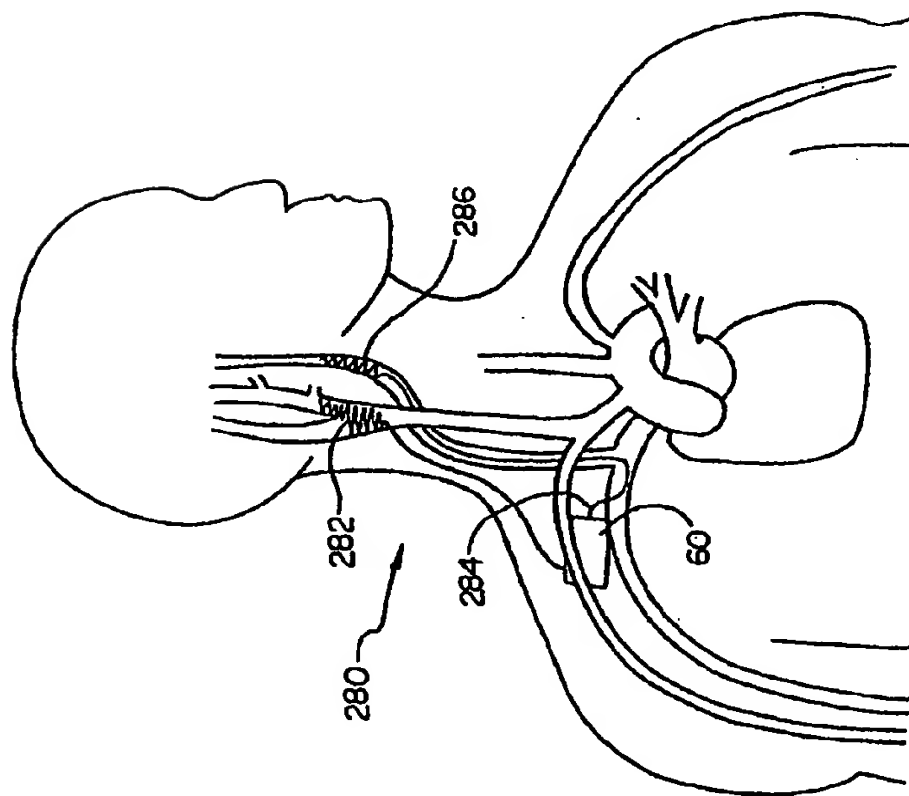

Fig. 15B

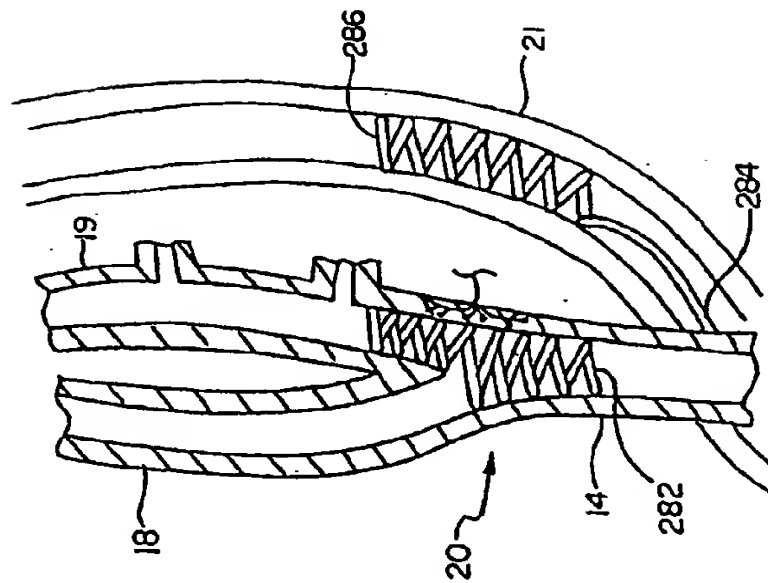

Fig. 16A

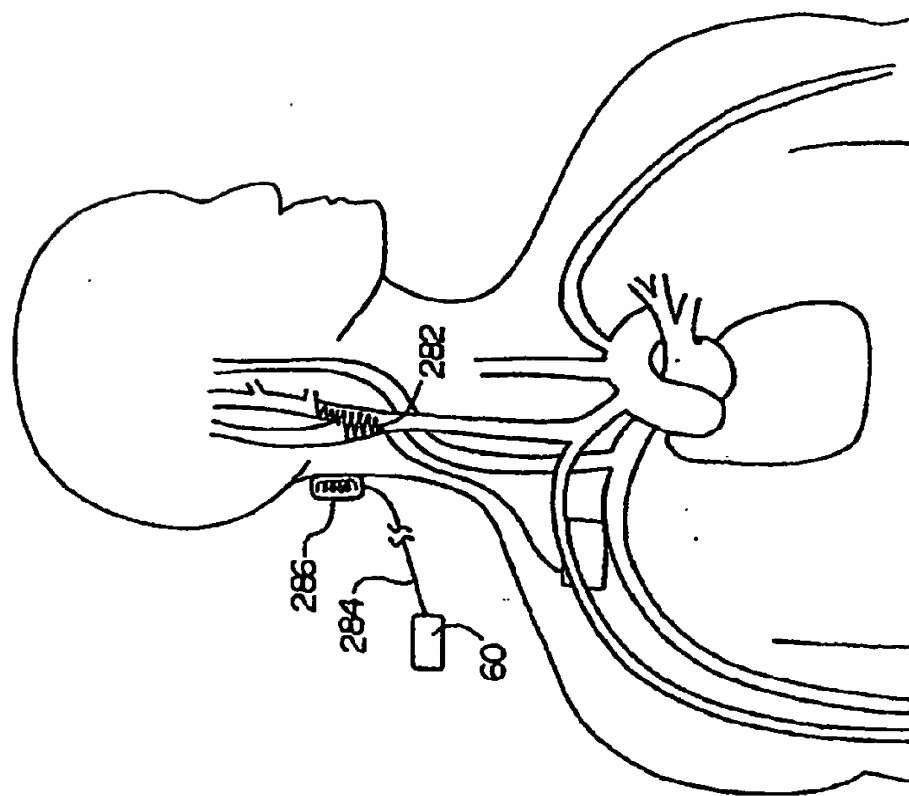

Fig. 16B



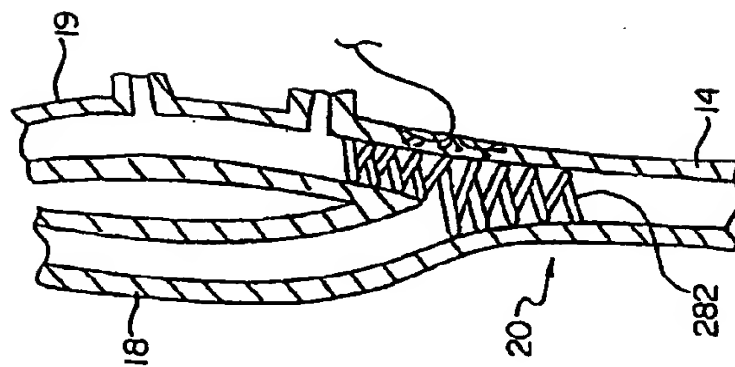

17/32

Fig. 17B

Fig. 17A



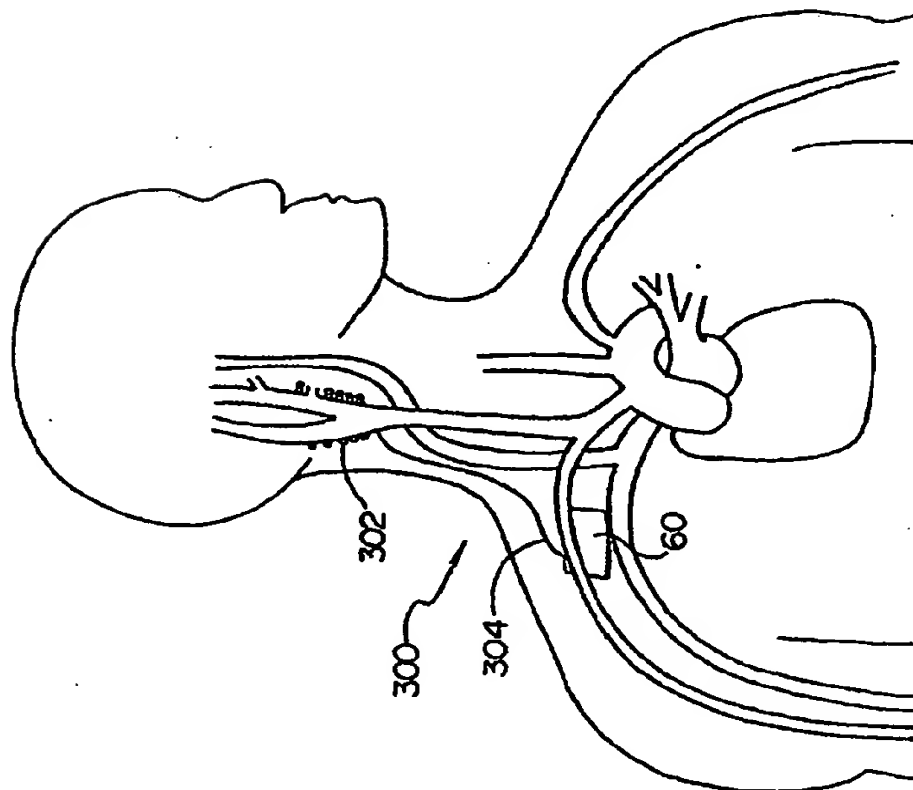

18/32

Fig. 18A

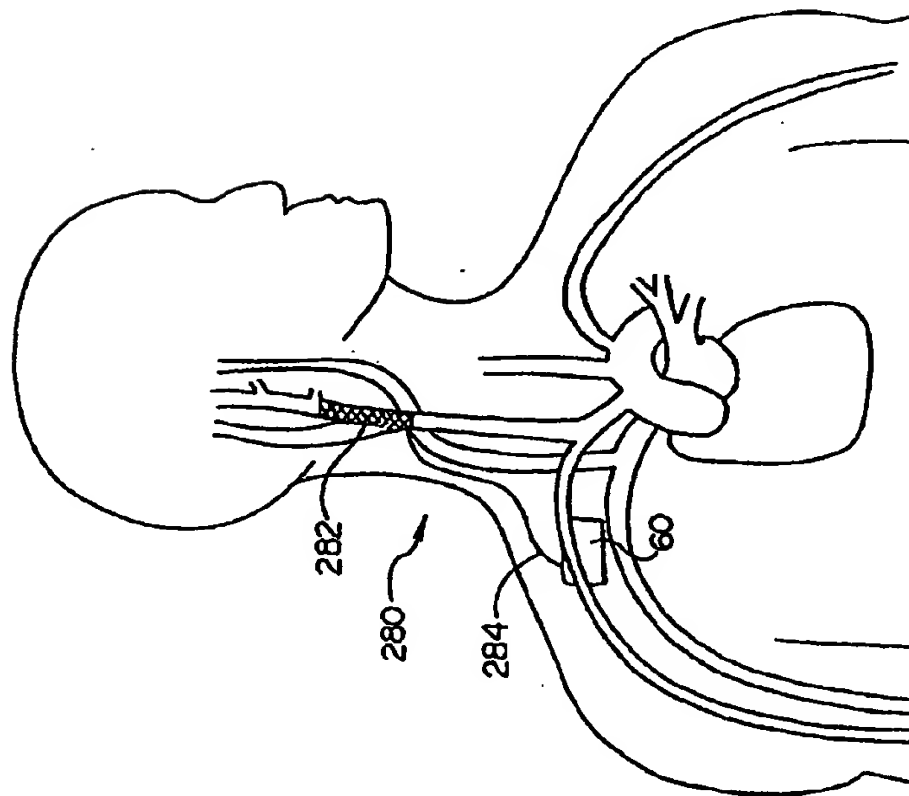

Fig. 18B

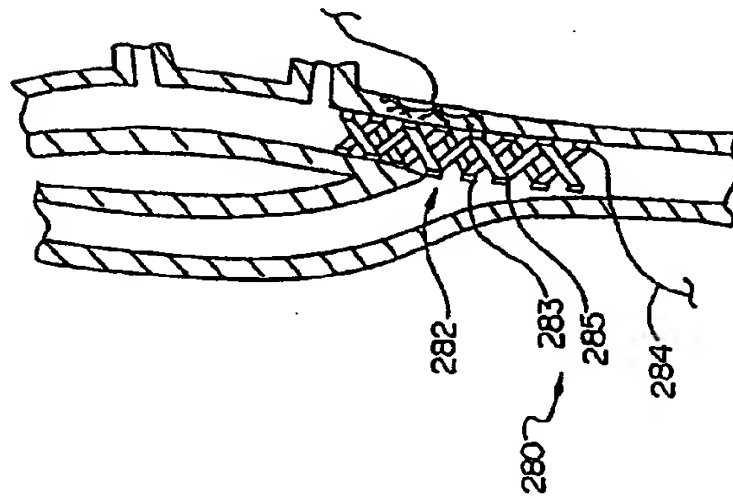

Fig. 19A

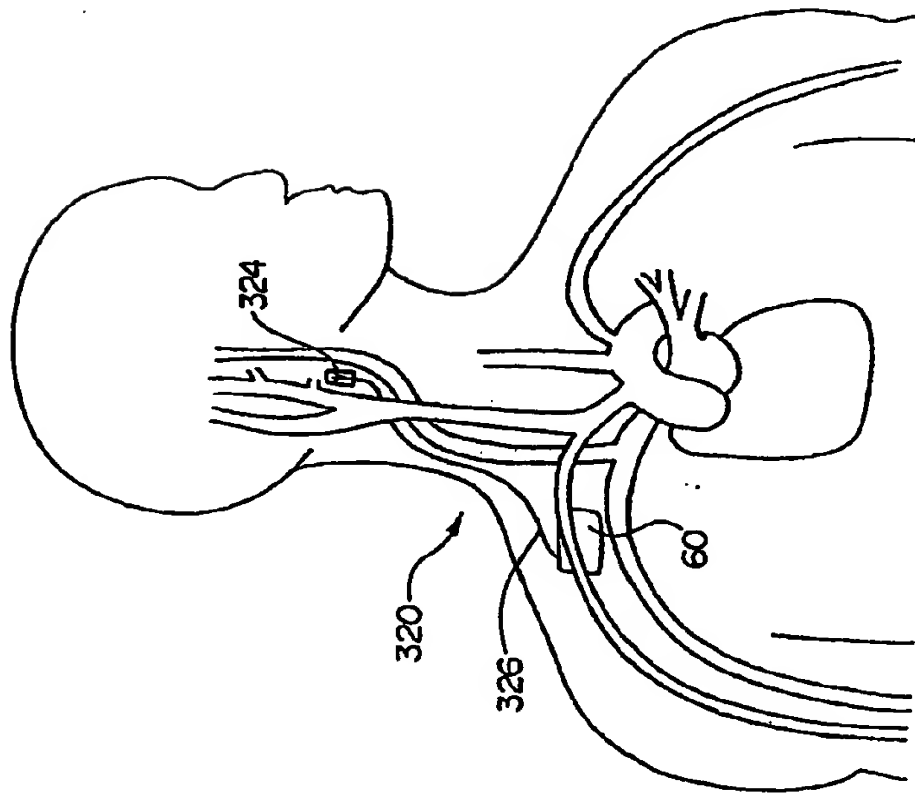

Fig. 19B

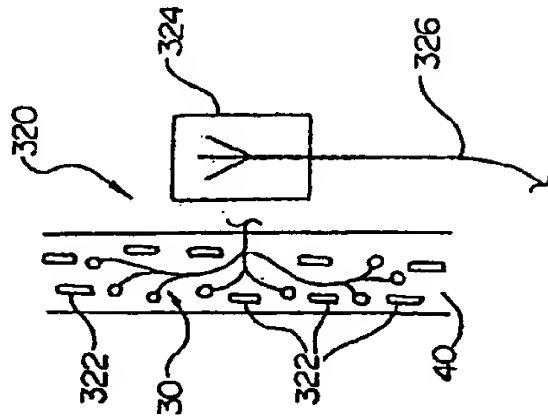

Fig. 20A

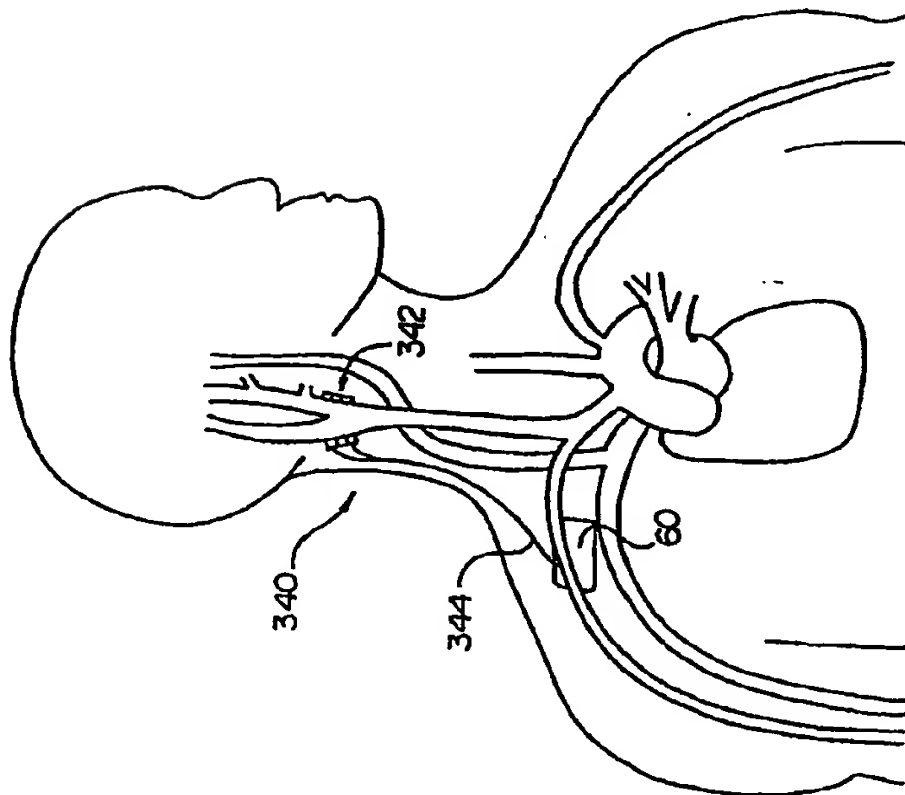

Fig. 20B



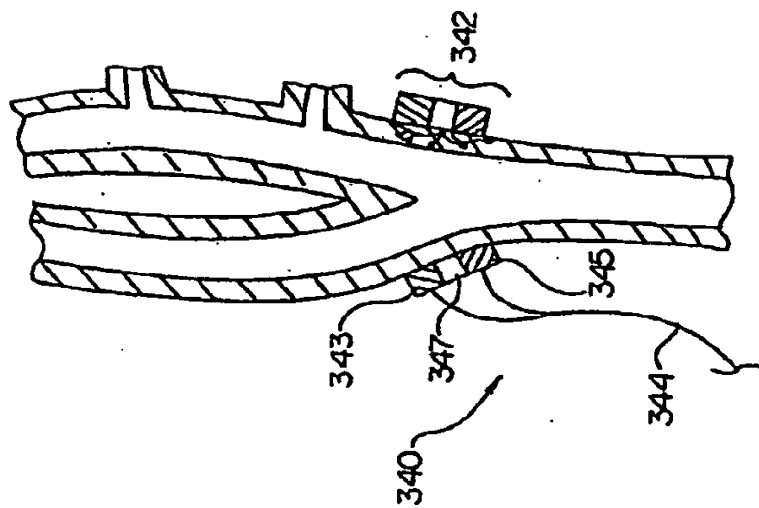

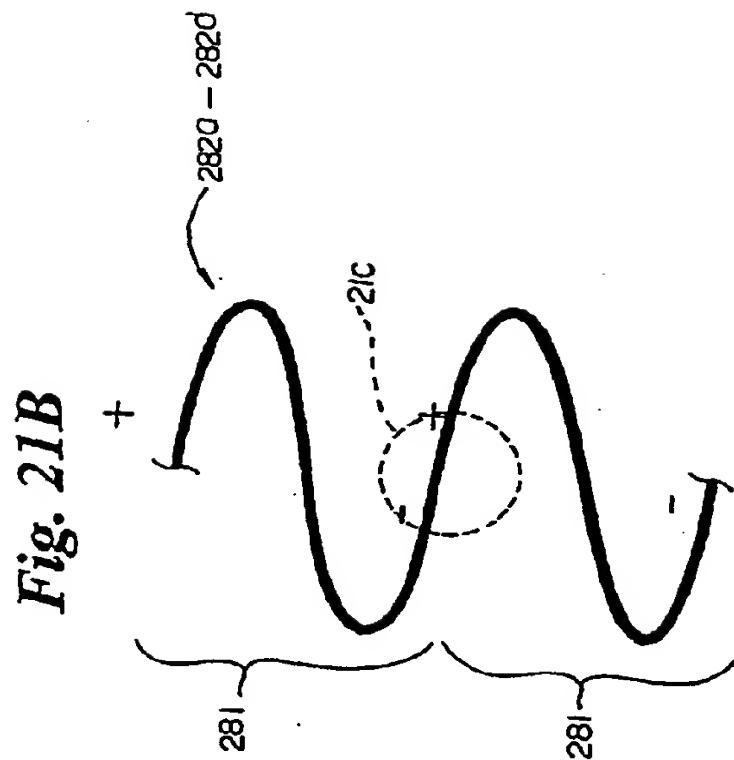

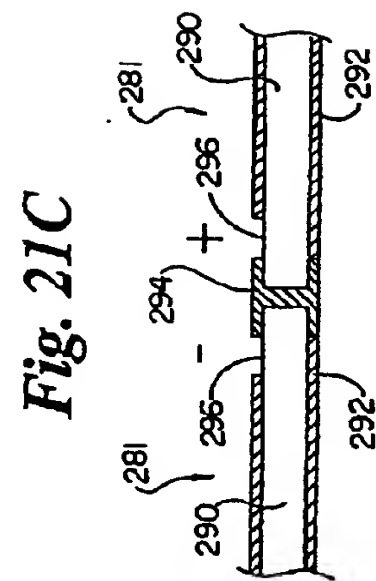

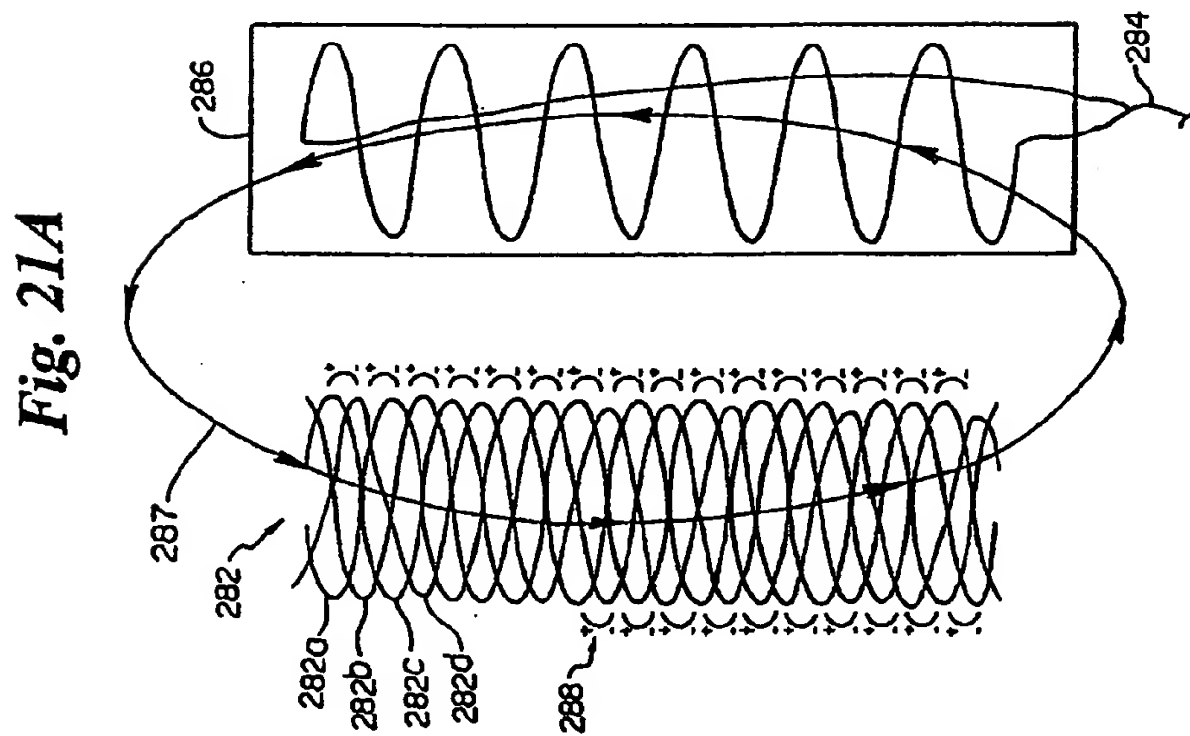

Fig. 22.

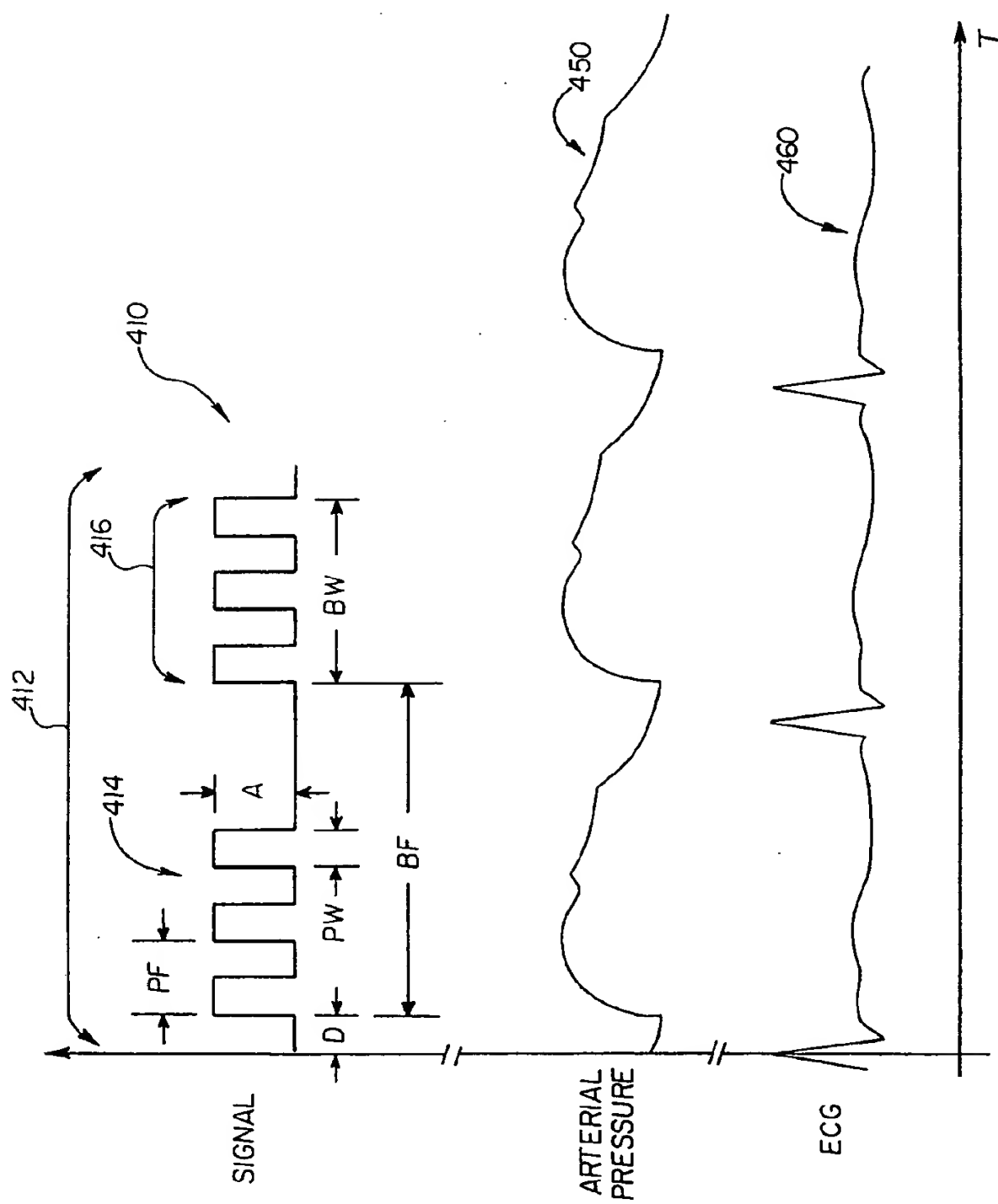

Fig. 23

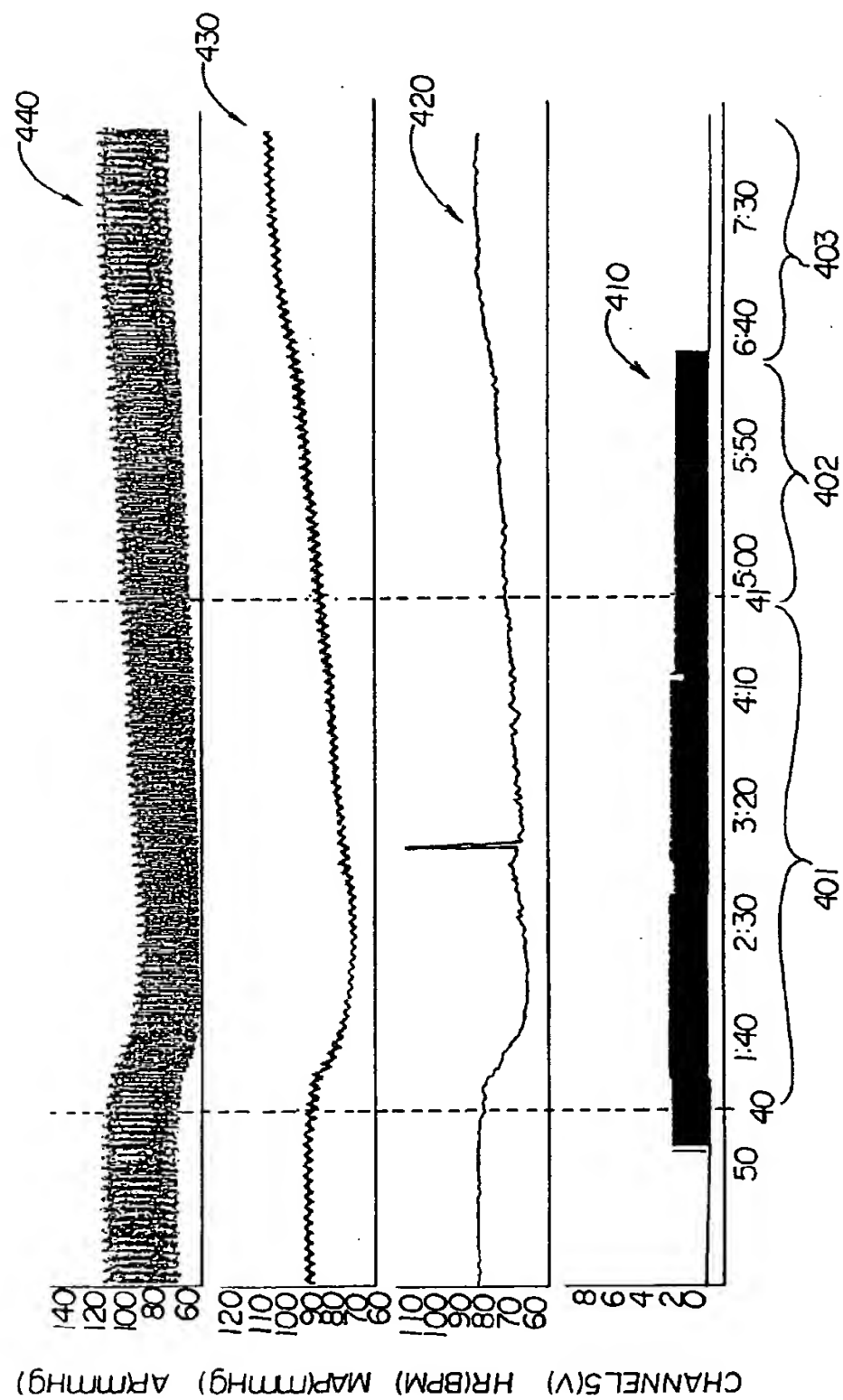

Fig. 24



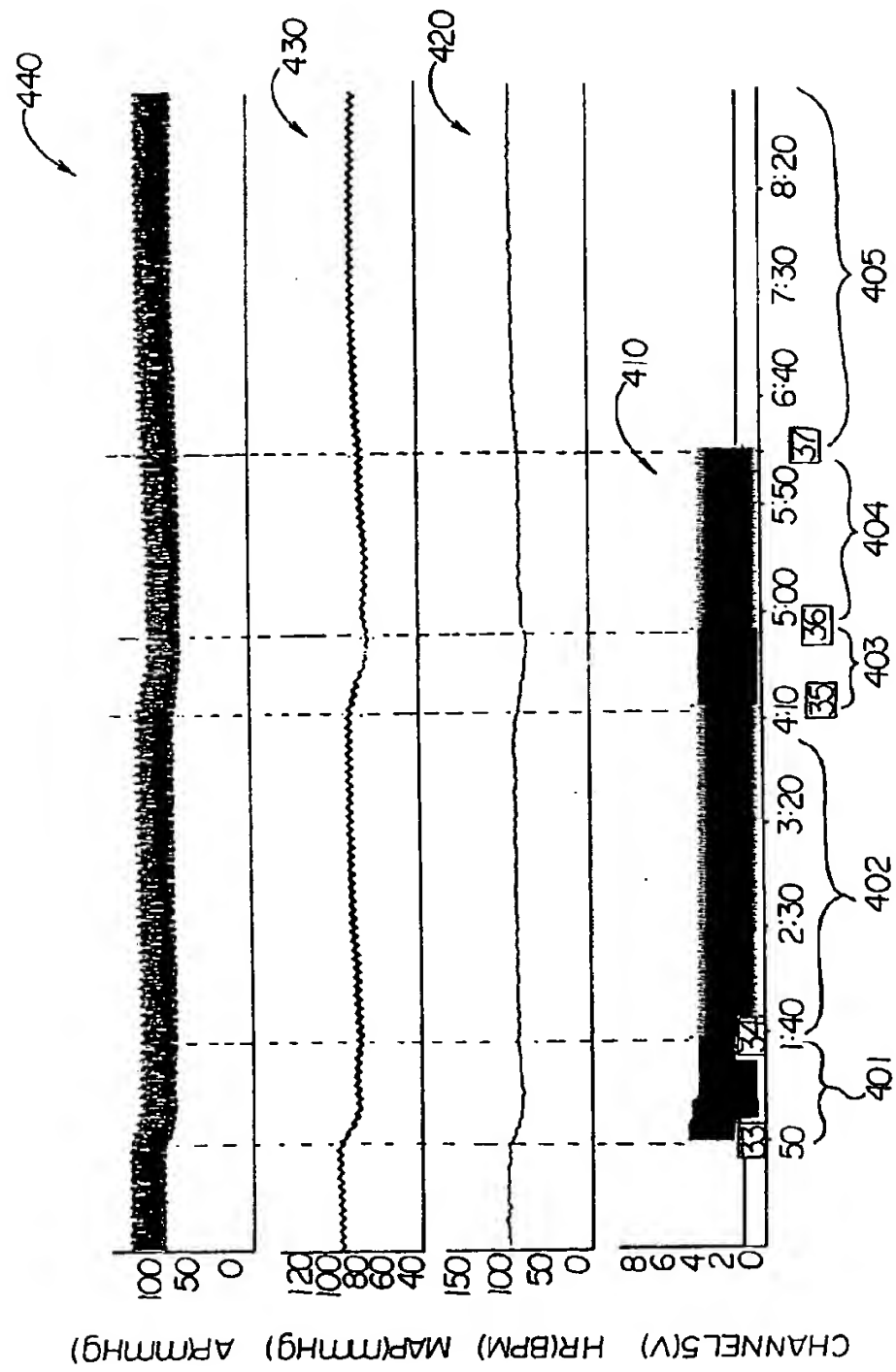

25/32

Fig. 25



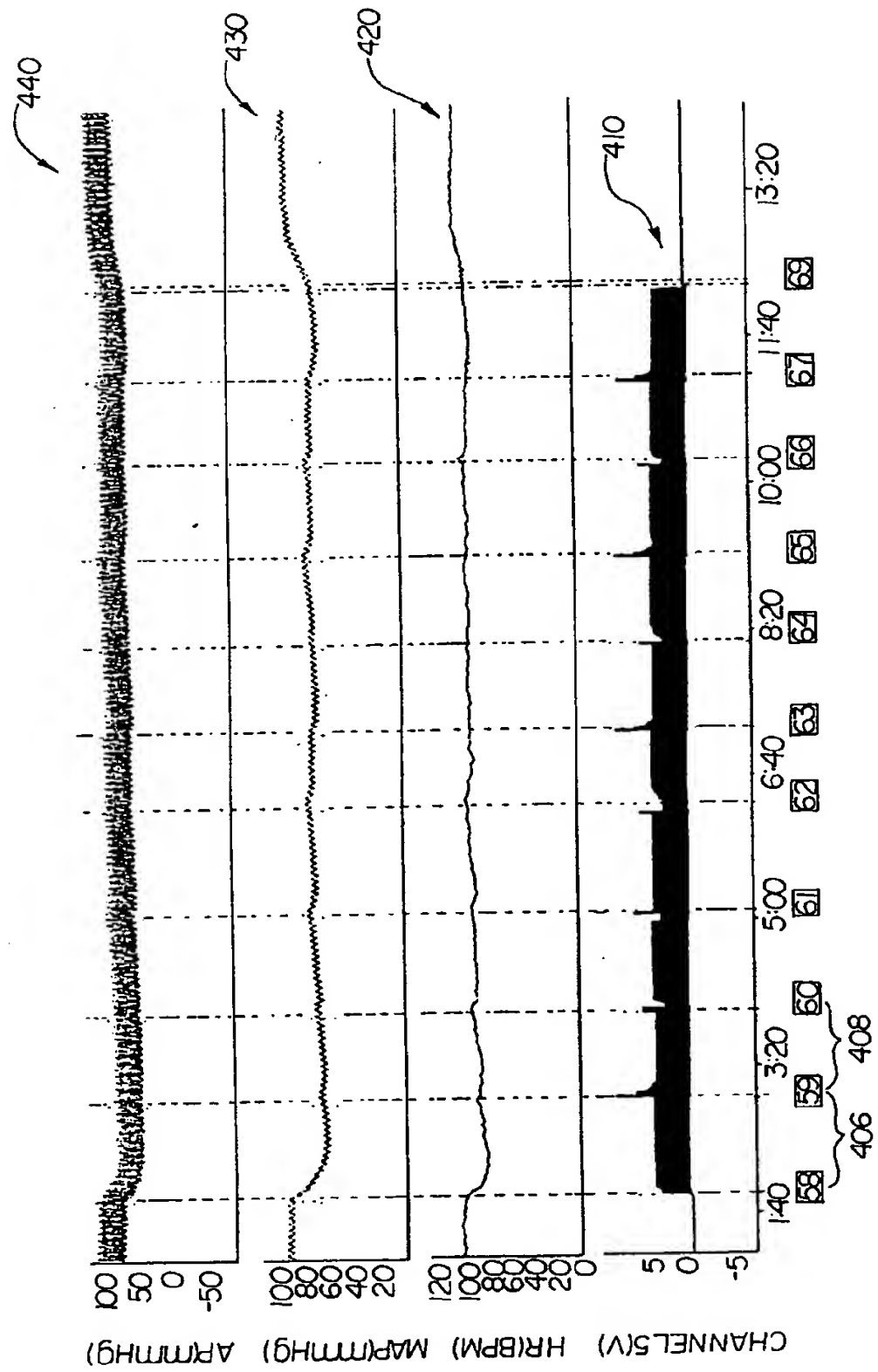

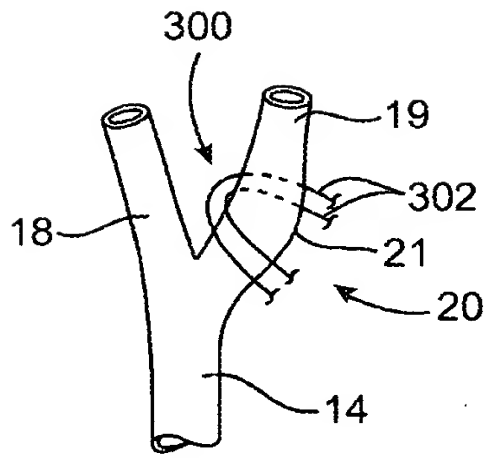

FIG. 22A

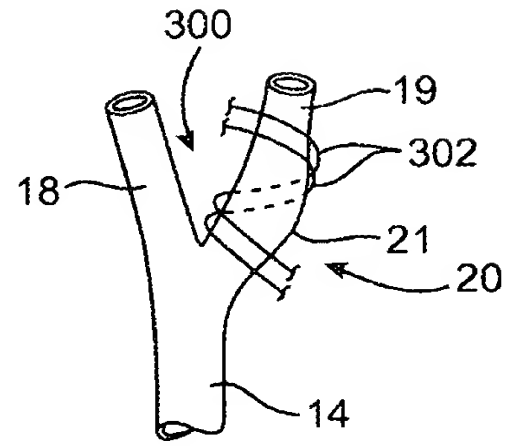

FIG. 22B

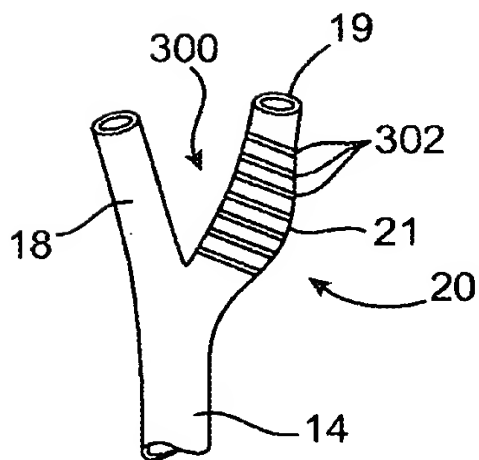

FIG. 22C

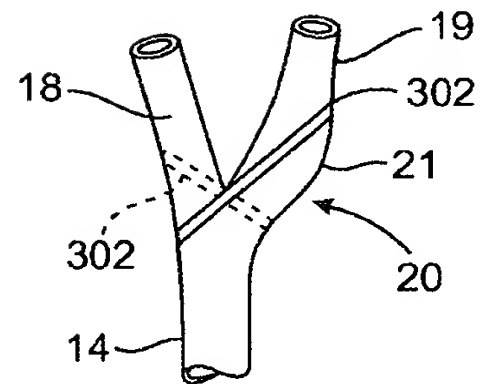

FIG. 22D

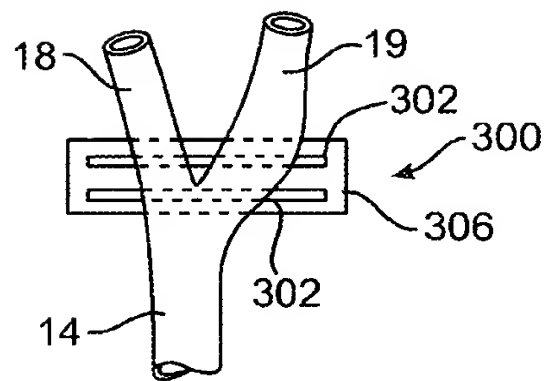

FIG. 22E

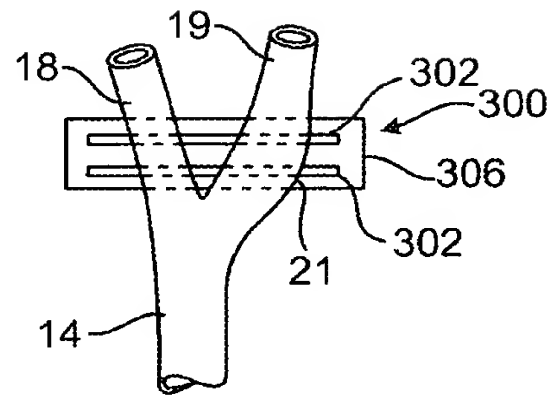

FIG. 22F

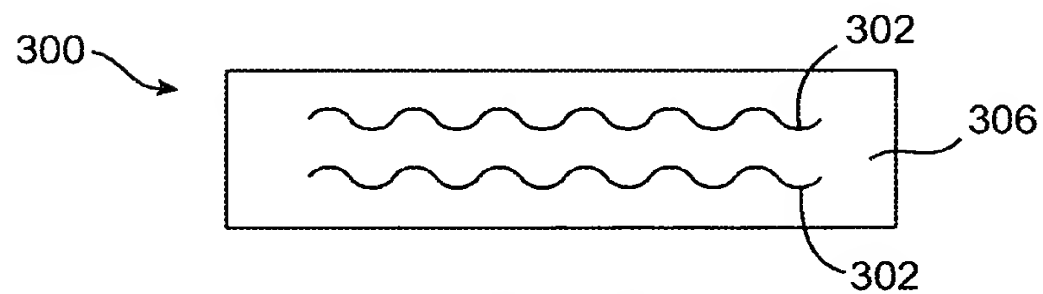

FIG. 23

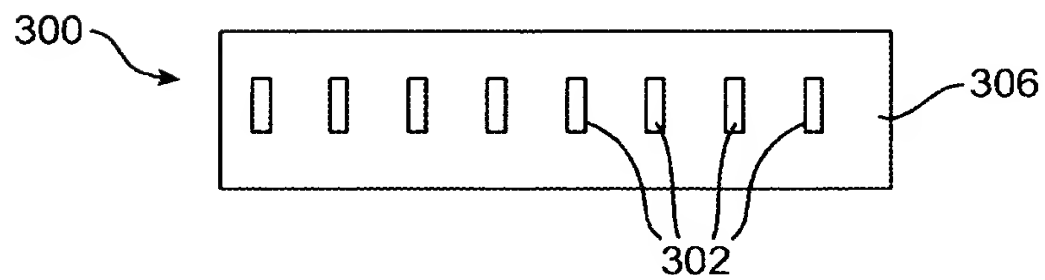

FIG. 24

FIG. 25

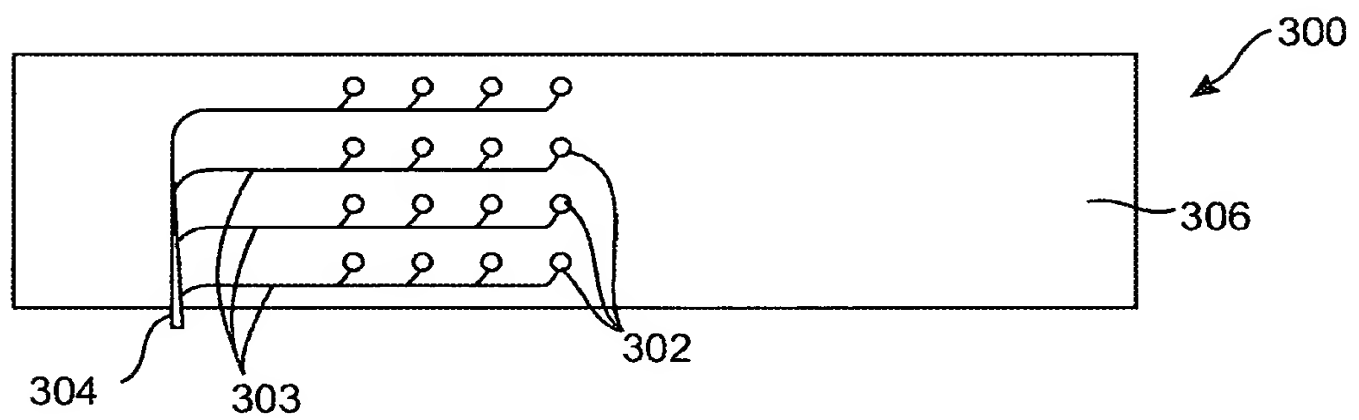

FIG. 26



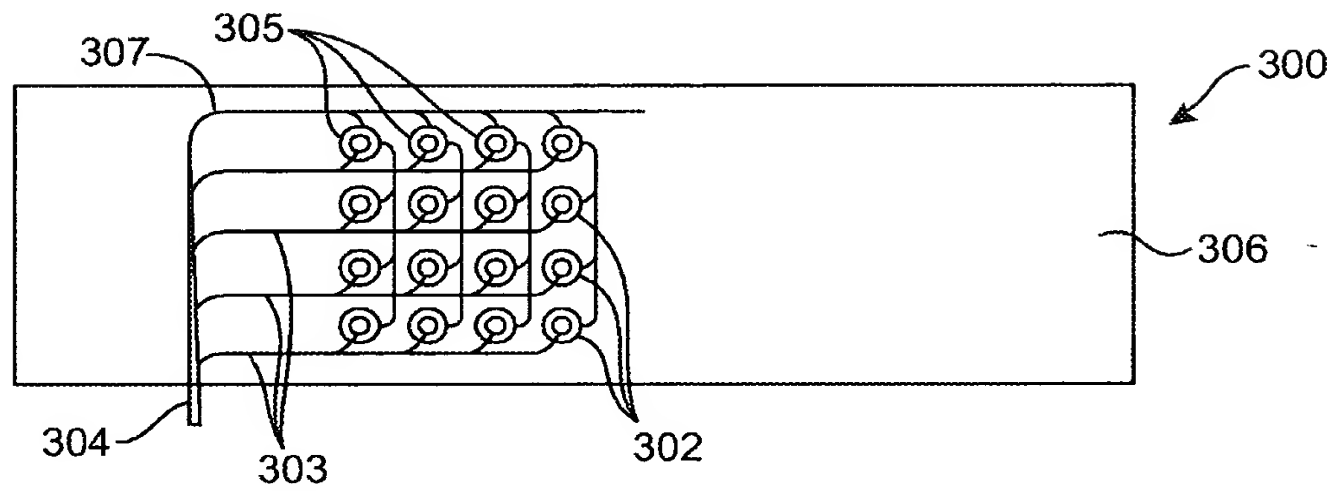

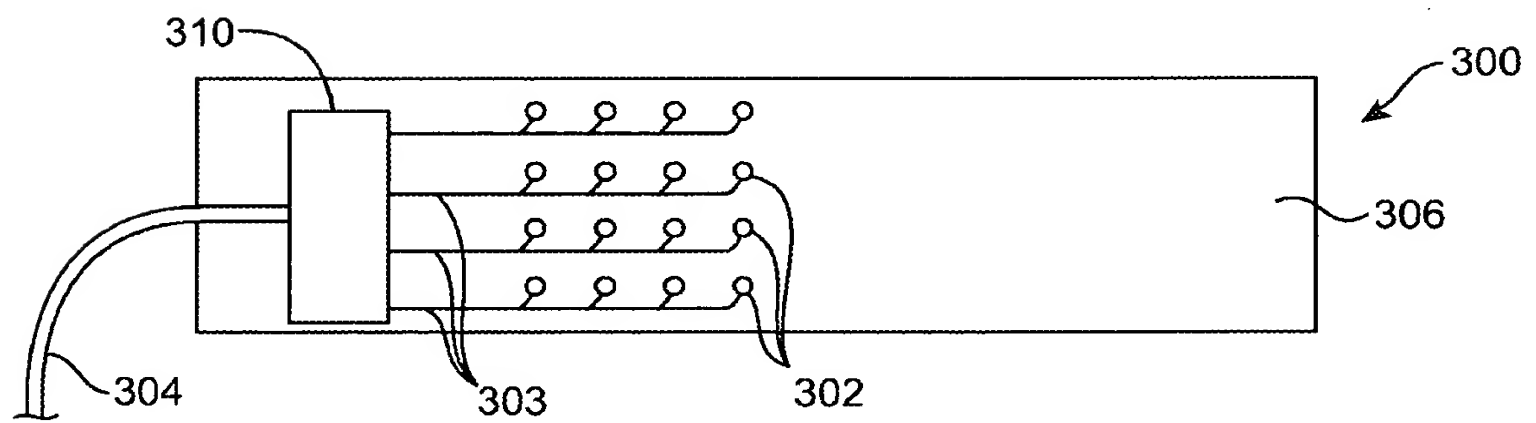

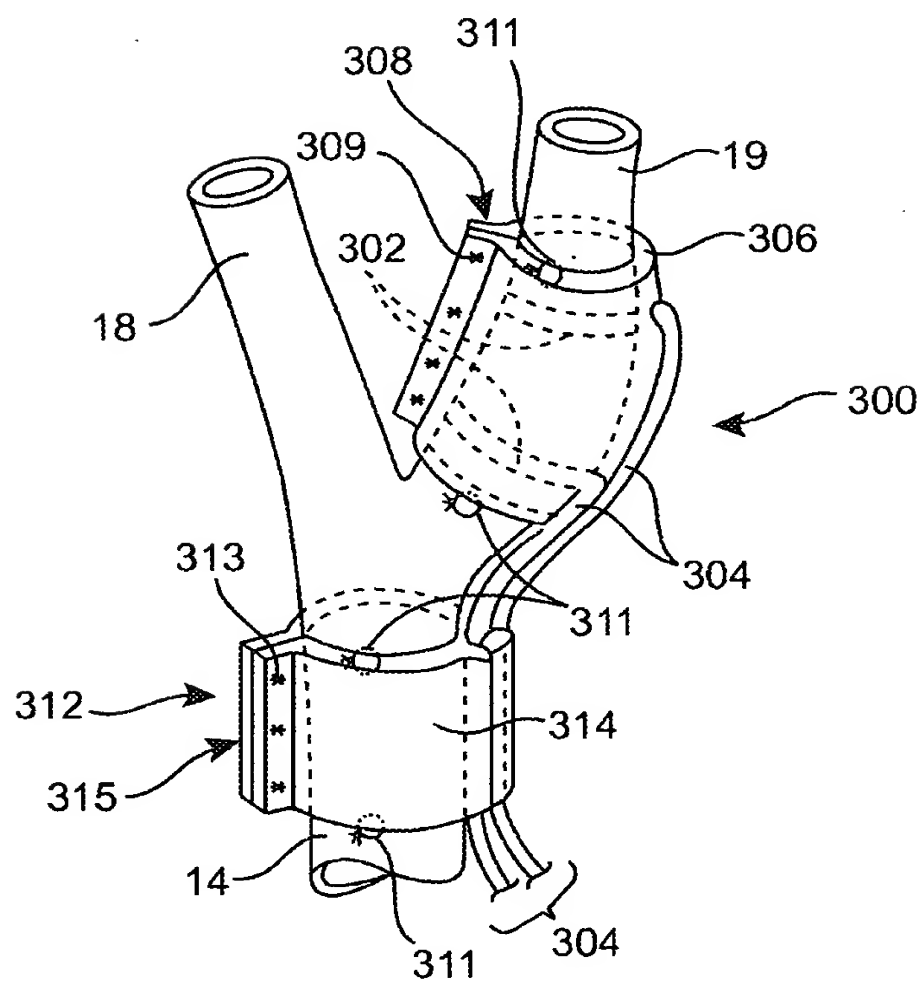

FIG. 29

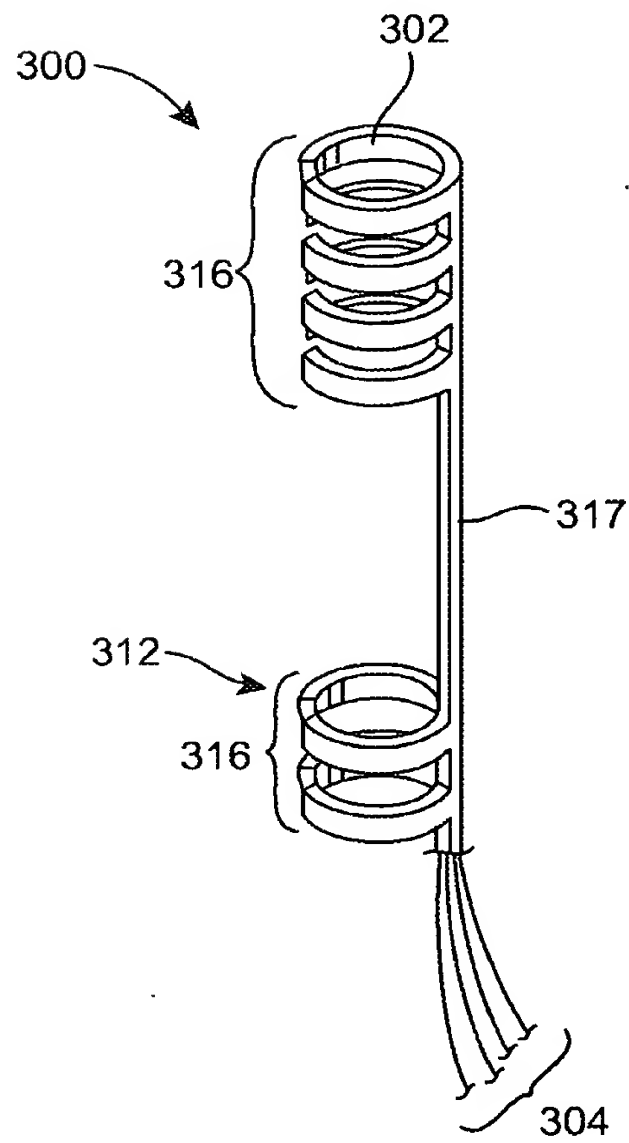

FIG. 30

